

Archive ouverte UNIGE

https://archive-ouverte.unige.ch

Article scientifique Article

e 2000

Published version

Open Access

This is the published version of the publication, made available in accordance with the publisher's policy.

Cementless hemispheric acetabular component in total hip replacement

Weber, Daniel; Schaper, L A; Pomeroy, D L; Badenhausen, W E (Jr); Curry, J I; Smith, M W; Suthers, K E

How to cite

WEBER, Daniel et al. Cementless hemispheric acetabular component in total hip replacement. In: International orthopaedics, 2000, vol. 24, n° 3, p. 130–133. doi: 10.1007/s002640000131

This publication URL:https://archive-ouverte.unige.ch/unige:55610Publication DOI:10.1007/s002640000131

© This document is protected by copyright. Please refer to copyright holder(s) for terms of use.

ORIGINAL PAPER

D. Weber · L.A. Schaper · D.L. Pomeroy W.E. Badenhausen Jr. · J.I. Curry · M.W. Smith K.E. Suthers

Cementless hemispheric acetabular component in total hip replacement

Accepted: 16 March 2000

Abstract A series of 198 total hip arthroplasties was performed using a porous-coated, hemispheric press-fit cup. One hundred and twenty-seven cups were available for clinical and radiological examination at mean follow-up of 10.6 years. The mean age at the index procedure was 61.2 years. The mean Harris hip score at final follow-up was 89.8. Three cups were revised for aseptic loosening and two liners were changed for eccentric wear and pelvic osteolysis. Nine additional patients showed mild or suspected osteolysis. Two cups were rated "fibrous" stable. There was no correlation between additional screw fixation of the press-fit cup and osteolysis or revision.

Résumé Nous avons réalisé une étude rétrospective comprenant 127 prothèses totales de la hanche en utilisant une cupule acetabulaire non cimentée. 'Age moyen des patients lors d'intervention était de 61.2 ans. La durée moyenned' observation post-operatoire était de 10.6 ans. Le score de Harris lors du dernier examen clinique était de 89.9. Trois cupules étaient révisées pour descellement aseptique et deux inserts en polyéthylène étaient changés pour usure et ostéolyse. Neuf autres patients montraient une ostéolyse discrète. Deux cupules étaient stables avec une fixation dite «fibreuse». Aucune corrélation entre utilisation de vis pour la fixation primaire et le développement d'osteolyse n'a été trouvée.

D. Weber (🖂)

Clinic of Orthopaedic Surgery and Traumatology,

University Hospital, Rue Micheli-du-Crest 24, 1211 Geneva, Switzerland

e-mail: danielweber61@hotmail.com

Tel.: +22-372-3311, Fax: +22-372-7799

The Louisville Institute for Joint Replacement

and The Arthroplasty Foundation, 234 East Gray Street, Suite 332, Louisville 40202, KY, USA

Introduction

Optimal fixation for acetabular components in total hip arthroplasty is controversial [12,24]. Whereas stem fixation has shown significant improvements in mid-and long-term outcome studies for cementless and cemented (modern cement technique) fixation [14,32], the cup fixation has clearly become the major factor for hip replacement failure rates [4,12,13,24]. Many reported series show increasing osteolysis and loosening of cemented and cementless bone ingrowth sockets at mid- to long-term follow-up [2,5,11,15,16,18,21,24,26]. Current problems include modularity [1,5,17], socket-fixation [7,21,30,33], thickness [3,28,31] and backside wear [6] of polyethylene liners as well as size and quality of articulating heads [22]. Because of the high costs of revision surgery, the cup fixation has become a major concern not only for patients and orthopaedic surgeons, but also for third party payers.

The purpose of this study is to present the results of our series of cementless bone ingrowth modular sockets of one specific design with mean follow-up of 10.6 years.

Materials and methods

Between May 1987 and July 1993, 198 total hip arthroplasties (THA) using a press-fit acetabular component were performed by the senior authors (L.A.S., D.L.P., W.E.B.Jr.) at The Louisville Institute for Joint Replacement and The Arthroplasty Foundation, Louisville, Ky., USA.

The THAs were performed in routine primary cases. Thirtyeight patients did not return for follow-up and 33 patients died due to unrelated causes before their 6-year follow-up. The status of their hips was unknown and they were considered lost to followup and therefore not included in the study. At the time of review, 127 THA in 115 patients with a minimum 6-years follow-up had complete data and were included in the final study group. Clinical follow-up information was obtained by physical examination, interview and patient evaluation forms and questionnaires.

Radiographic examination included an anteroposterior pelvic film, centered over the pubic symphysis and a Lowenstein-lateral roentgenogram. The roentgenograms were taken immediately

L.A. Schaper \cdot D.L. Pomeroy \cdot W.E. Badenhausen, Jr. \cdot J.I. Curry M.W. Smith \cdot K.E. Suthers



Fig. 1 *Opti-Fix cup*. Porous coating with titanium beads. Holes allow additional screw fixation at multiple sites

postoperative, at 3, 6 and 12 months after the THA and annually thereafter. The angle of inclination of the cup was measured [34] and radiolucent lines (,,linear" osteolysis) and expansile osteolysis (dissolution of bone) [35] were evaluated in the three zones described by DeLee and Charnley [9].

Cups presenting without any radiolucent line or a discrete line in zone one or three were considered as bone ingrown and stable. Cups presenting with a radiolucent line in two or three zones in an asymptomatic patient were considered as fibrous stable. Cups presenting with a radiolucent line in two or three zones in a symptomatic patient (groin pain) were considered as fibrous unstable.

The mean follow-up was 10.6 years (range 6–13 years). The mean age at the time of surgery was 61.2 years (range 29–85 years). There were 75 females and 52 males. The preoperative diagnoses were: osteoarthritis 88 hips, avascular necrosis in 23 hips, rheumatoid arthritis in 4 hips, hip fractures combined with osteoarthritis in 10 hips and 2 developmental dysplasia of the hip. Other co-morbidities included coronary artery disease (23 patients), hypertension (19 patients), obesity (8 patients), diabetes (10 patients) and nonmetastatic cancer (7 patients).

The Opti-Fix acetabular component (Smith and Nephew Richards Orthopaedics, Memphis, Tenn., USA) was used in all patients. This is a porous coated, hemispheric press-fit acetabular shell with multiple holes (15–21) placed symmetrically over the entire hemisphere (Fig. 1.) allowing additional screw fixation in any position. The shell and the screws consist of a titanium 6 aluminium 4 vanadium alloy. The shell is coated with titanium beads (porosity 250–350 m). The liner (UHMW-polyethylene) is snaplocked into the shell. The acetabulum was under-reamed by 1 mm to obtain a press-fit of the cup. In very osteoporotic bone or if ideal press fit could not be obtained, additional screws (one–three) were inserted to enhance primary stability.

In addition to the Opti-Fix cup, 89 procedures incorporated a noncemented femoral stem (73 Opti-Fix stems and 16 stems of different manufacturers). The remaining 38 hips received a cemented stem of a different manufacturer (Precision stem, How-medica, Rutherford, N.J., USA). Two head sizes were used; 32 mm (in 100 hips; 70 metal and 30 ceramic) and 28 mm (in 27 hips; 19 metal and 8 ceramic). The diameters of the cups were measured for the hips by using 32 mm and 28 mm heads. Survivorship analysis for the cup was performed according to Dobbs [10]. Clinical results were calculated using the Harris hip score (HHS).

Results

Preoperatively the mean HHS for all 127 hips was 43.7 (range 3–79). At the most recent follow-up evaluation the mean HHS reported was 89.8 (range 57–100). No patient was eliminated due to debilitating factors other than the joint. When comparing clinical scores, no significant

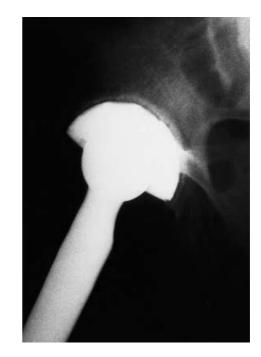

Fig. 2 Roentgenogram (Lowenstein-lateral view) of an Opti-Fix cup. A 43-year-old, symptomatic, female patient, at 9-years follow-up. Linear radiolucent line present in zone 1, 2 and 3; cup fibrous "unstable". Small acetabular component measuring 46 mm, 28 mm head (ceramic) and (thin) excentrically worn polyethylene liner

differences were found with respect to age, sex or disease process. No early or late infections were observed. One patient experienced a nonfatal pulmonary embolism.

Radiographic evaluation at the last visit revealed that all hips had 90% or greater coverage of the acetabular shell and no vertical position over 50° was observed. The linear penetration rate was not measured. Three cups were revised for aseptic loosening, two loose and one fibrous "unstable" at 2.4, 5 and 9 years after the initial procedure. One of these cups (fibrous "unstable") was very small (46 mm diameter) and a 28 mm ceramic head was used (Fig. 2.); at revision surgery at 9 years, the liner showed eccentric wear and cold flow. The other two revised cups had a 50 mm (32 mm head) and a 52 mm (28 mm head) outside diameter. In two other patients the liners were revised for painful eccentric wear and mild expansile osteolysis in zone 2; no additional bone grafting was necessary at the time of revision surgery, but the head size was changed from 32 mm to 28 mm. None of the revised cups were initially inserted with additional screws.

Fourteen of the 127 hips showed some amount of osteolysis [35]. These changes occurred after the 4 years follow-up in 13 cases. The 5 revisions have been described above. In 9 additional hips osteolysis was mild or suspected and the patients were asymptomatic. Twelve (6 ceramic and 6 metal) of these 14 THA used heads of 32 mm diameter. Two of the 28 mm cups showed osteolysis. This difference was statistically not significant at P < 0.10. In respect to whether the femoral head was made of metal or ceramic no difference in the occurrence of osteolysis was observed. There was almost no difference between the mean diameters of the cups used with 32 mm or 28 mm heads (0.5 mm).

There was a total of 18 cups fixed additionally by one to three screws. Only 1 (not revised) of the 14 cups showing osteolysis was fixed by two additional screws. Cumulative survivorship for this cup type between 12 and 13 years is 0.94 according to Dobbs [10].

Discussion

Acetabular cup fixation has become the major concern in THA since the introduction of so-called second generation cementing techniques. Several noncemented stem designs improved medium and long-term results for stem fixation drastically [14,32]. Although the new cementing techniques had also improved the results of cemented cup fixation, reported revision (and loosening) rates were still relatively high with 10% (and 22%) at 15 years [20,24]. Loosening rates for noncemented acetabular cups for short-term follow-up range between 0 and 8% with appearance of radiolucencies in 0–11% [2,8,11, 13,18,25,29]. A few studies reported results for a minimum of 10 years follow-up with loosening rates from 0 to 15% and radiolucencies from 0–56% [19,27].

We present a series of 127 THA performed with a press-fit porous-coated acetabular cup that has the special characteristic of having multiple, symmetrically placed holes over the entire hemisphere. This allows additional screw fixation at any desired location in the cup to enhance primary stability.

To our knowledge, this is the only study with a longterm follow-up of 10.6 years of this specific type of implant [23]. Although the Opti-Fix-cup is no longer available our findings may be of interest with regard to the ongoing discussion about cementless cup fixation, additional fixation by screws, backside wear and osteolysis because of the specific design features of this implant.

In our series of 127 primary THAs, the rate of mechanical failure for aseptic loosening was 2.4% and the combined revision rate for aseptic loosening as well as liner exchange only, was 4%. Overall, pelvic osteolysis (linear and expansile) [35] was noted in 11%.

In one symptomatic fibrous unstable cup (Fig. 2.), the polyethylene liner was thinner than 6 mm. This has been demonstrated as being a major risk factor for polyethylene wear [3]. At revision surgery, the liner showed eccentric wear and cold flow. In three of the other four revision cases, as well as in all additional 9 cases presenting with some amount of (linear or expansile) osteolysis, heads of 32 mm diameter were used. This head diameter has been shown to increase shear stresses [22] and therefore polyethylene wear and potentially osteolysis, which are supported by our findings. Additionally, it has been shown that in THAs with use of modular acetabular components, thinner polyethylene liners are used and, as a result, more wear was found than in nonmodular cups [1,5,17].

Although the number of our cases is limited, we could find no difference in the occurrence of osteolysis between metal and ceramic 32 mm heads. We found no evidence that the use of additional screws increases the incidence of osteolysis [13].

Our results suggest that the Opti-Fix cup with multiple holes presents sufficient surface of porous coating with good ingrowth capabilities of the titanium beads as well as a stable locking mechanism, and therefore minimized polyethylene backside wear. Although the 10.6year follow-up results are promising and match well with other successful implants, attention must be paid to the fact that holes in the metal shell are pathways for backside generated polyethylene particles. That may lead to osteolysis as suggested by Maloney and Yamaguchi [21,33] and as demonstrated in our radiological examinations. The specific design of this cup with multiple holes placed symmetrically over the entire hemisphere may favor circumferential osteolysis that could lead to microfractures of ingrown bone-bridges.

We therefore believe that metal acetabular shells should have only a minimum of holes for additional fixation. If stable fixation can possibly be achieved without screws, the holes in the cup should be turned (inferiorly) away from the optimal fixation zones of the acetabulum.

No benefits in any form have been received or will be received from a commercial party related directly or indirectly to the subject of this article.

Acknowledgements This study has been supported by a grant from the Swiss Society of Orthopaedic Surgeons.

References

- Bankston AB, Cates H, Ritter MA, Keating EM, Faris PM (1995) Polyethylene wear in total hip arthroplasty. Clin Orthop 317:7–13
- Barrack RL, Folgueras A, Munn B, Tvetden D, Sharkey P (1997) Pelvic lysis and polyethylene wear at 5–8 years in an uncemented total hip. Clin Orthop 335:211–217
- Bartel DL, Bicknell VL, Wright TM (1986) The effect of conformity and thickness and material on stresses in ultra high molecular weight components for total joint replacement. J Bone Joint Surg [Am] 68:1041–1051
- Boehler M, Krismer M, Mayr G, Muehlbauer M, Salzer M (1998) Migration measurement of cementless acetabular components: value of clinical and radiographic data. Orthopedics 21:897–900
- Cates HE, Faris PM, Keating EM, Ritter MA (1993) Polyethylene wear in cemented metal-backed acetabular cups. J Bone Joint Surg [Br] 75:249–253
- Chen PC, Mead EH, Pinto JG, Colwell CW (1995) Polyethylene wear debris in modular acetabular prostheses. Clin Orthop 317:44–56
- Davies MS, Parker BC, Ward DA, Hern E, Hua J, Walker PS (1999) Migration of the uncemented CLS acetabular component. Orthopedics 22:219–222
- Dearborn JT, Murray WR (1998) Arthopor 2 acetabular component with screw fixation in primary hip arthroplasty. A 7- to 9-year follow-up study. J Arthroplasty 13:299–310
- DeLee JG, Charnley J (1976) Radiological demarcation of cemented sockets in total hip replacement. Clin Orthop 121:20–32

- Dobbs HS (1980) Survivorship of total hip replacements. J Bone Joint Surg [Br] 62:169–173
- Dominkus M, Wanivenhaus AH, Morscher M, Powell G, Krismer M, Woelfl G (1998) Different cup migration in rheumatoid arthritis and arthrosis. A radiographic analysis of 127 uncemented acetabular cups. Acta Orthop Scand 69:455–462
- Dorr LD (1996) Fixation of the acetabular component: The case for cementless bone ingrowth modular sockets. J Arthroplasty 11:3–6
- Dorr LD, Wan Z, Cohen J (1998) Hemispheric titanium porous coated acetabular component without screw fixation. Clin Orthop 351:158–168
- Engh CA Jr, Culpepper WJ 2nd, Engh CA (1997) Long-term results of use of the anatomic medullary locking prosthesis in total hip arthroplasty. J Bone Joint Surg [Am] 79:177–184
- Griffith MJ, Seidenstein MK, Williams D, Charnley J (1978) Socket wear in Charnley low-friction arthroplasty of the hip. Clin Orthop 137:37–47
- Hellman EJ, Capello WN, Feinberg JR (1999) Omnifit cementless total hip arthroplasty. A 10-year average follow up. Clin Orthop 364:164–174
- Hernandez JR, Keating EM, Faris PM, Meding JB, Ritter MA (1994) Polyethylene wear in uncemented acetabular components. J Bone Joint Surg [Br] 76:263–266
- Incavo SJ, Ames SE, DiFazio FA, Howe JG (1996) Cementless hemispheric acetabular components. A 4- to 8-year follow-up report. J Arthroplasty 11:298–303
- Kim Y-H, Kim J-S, Cho S-H (1999) Primary total hip arthroplasty with a cementless porous-coated anatomic total hip prosthesis. 10- to 12-year results of prospective and consecutive series. J Arthroplasty 14:538–548
- 20. Madey SM, Callaghan JJ, Olejniczak JP, Goetz DD, Johnston RC (1997) Charnley total hip arthroplasty with use of improved techniques of cementing. The results after a minimum of fifteen years of follow-up. J Bone Joint Surg [Am] 79:53–64
- Maloney WJ, Peters P, Engh CA, Chandler H (1993) Severe osteolysis of the pelvis in association with acetabular replacement without cement. J Bone Joint Surg [Am] 75:1627–1635
- Morrey BF, Ilstrup D (1989) Size of the femoral head and acetabular revision in total hip-replacement arthroplasty. J Bone Joint Surg [Am] 71:50–55

- Raffai E, Roy AG, Bornais S, Duchesne R (1997) Polyethylene wear of the Optifix cementless acetabular component after 5 years. Ann Chir 51:845–847
- 24. Ranawat CS, Peters LE, Umlas ME (1996) Fixation of the acetabular component: The case for cement. J Arthroplasty 11:1–3
- Roffman M, Kligman M (1999) Cementless coated and noncoated Mathys acetabular cups: radiographic and histologic evaluation. Orthopedics 22:39–41
- Rorabeck CH, Bourne RB, Mulliken BD, Nayak N (1997) Acetabular osteolysis with cementless cups; a 5 to 7 year followup. Acta Orthop Belg 63 [Suppl] 10:83–92
- Smith SE, Estok DM, Harris WH (1998) Average 12-year outcome of a chrome-cobalt, beaded, bony ingrowth acetabular component. J Arthroplasty 13:50–60
- Sychterz CJ, Engh CA, Jr, Shah N, Engh CA (1997) Radiographic evaluation of penetration by the femoral head into the polyethylene liner over time. J Bone Joint Surg [Am] 79:1040–1046
- Volkmann R, Schneider MA, Bretschneider C, Weise K (1999) More failures of uncemented acetabular screw-rings than of cemented polyethylene cups in total hip arthroplasty. Int Orthop 23:138–139
- Won C-H, Hearn TC, Tile M (1995) Micromotion of cementless hemispherical acetabular components. Does press-fit need adjunctive screw fixation? J Bone Joint Surg [Br] 77:484–489
- Woolson ST, Murphy MG (1995) Wear of the polyethylene of Harris-Galante acetabular components inserted without cement. J Bone Joint Surg [Am] 77:1311–1314
- Wroblewski BM, Siney PD (1993) Charnley low-friction arthroplasty of the hip. Long-term results. Clin Orthop 292:191–201
- Yamaguchi M, Bauer TW, Hashimoto Y (1999) Deformation of the acetabular polyethylene liner and the backside gap. J Arthroplasty 14:464–469
- 34. Yoder SA, Brand RA, Pedersen DR, O'Gorman TW (1988) Total hip acetabular component position affects component loosening rates. Clin Orthop 228:79–87
- Zicat B, Engh CA, Gokcen E (1995) Patterns of osteolysis around total hip components inserted with and without cement. J Bone Joint Surg [Am] 77:432–439